

Case History

Patient Information:

Age: 61

Chief Complaint: “My upper denture isn’t fitting right”.

History of Chief Complaint: 1 year history of a poorly fitting maxillary denture.

Dental History: Irregular care.

Medical History:

Significant Findings: Smokes one package per day for past 38 years

Current Medication: Atorvastatin CRANEX D

Allergies: None

Clinical Examination: See image.



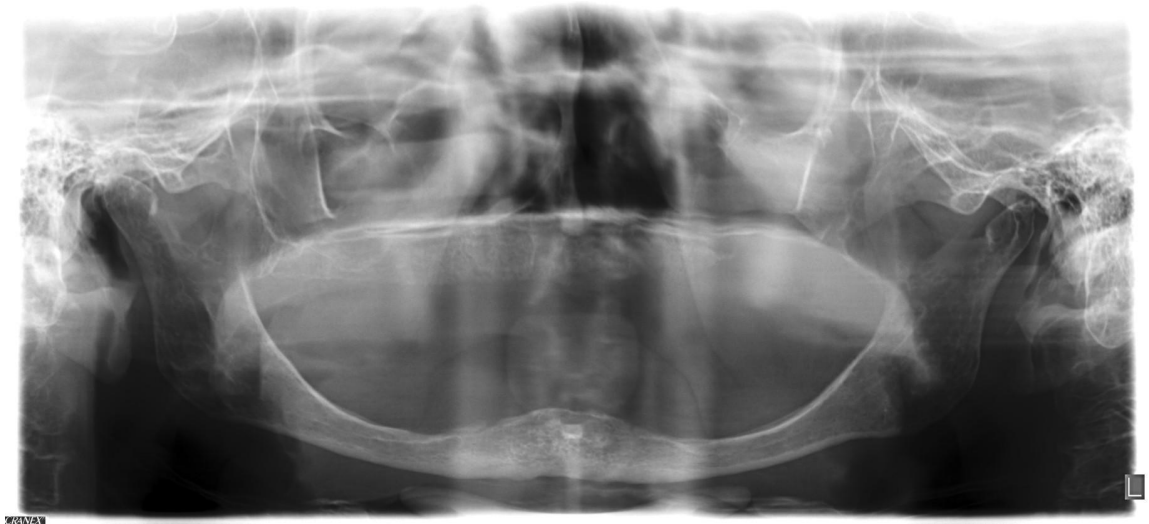

Micro Judgement : Identifying absent normal anatomy on a panoramic image.

STEM/QUESTION : Identifying the underlying disease.

ANSWER: Malignant disease.

PROFESSOR **ERNEST LAM**, DMD, MSc, PhD, FRCD(C)

The Dr. Lloyd & Mrs. Kay Chapman Chair in Clinical Sciences

Director, Oral & Maxillofacial Radiology Graduate Program

Associate Dean, Graduate Education



UNIVERSITY OF TORONTO
FACULTY OF DENTISTRY